

Print ISSN : 0972-8813
e-ISSN : 2582-2780

[Vol. 24(1) January-April 2026]

Pantnagar Journal of Research

(Formerly International Journal of Basic and
Applied Agricultural Research ISSN : 2349-8765)



G.B. Pant University of Agriculture & Technology
Pantnagar, U.S. Nagar; Uttarakhand, Website : gbpuat.res.in/PJR



ADVISORY BOARD

Patron

Prof. Shivendra Kumar Kashyap, Ph.D., Vice-Chancellor, G.B. Pant University of Agriculture and Technology, Pantnagar, India

Members

Prof. S. K. Verma, Ph.D., Director Research, G.B. Pant University of Agri. & Tech., Pantnagar, India

Prof. Jitendra Kwatra, Ph.D., Director, Extension Education, G.B. Pant University of Agri. & Tech., Pantnagar, India

Prof. S.S. Gupta, Ph.D., Dean, College of Technology, G.B. Pant University of Agri. & Tech., Pantnagar, India

Prof. D. Kumar, Ph.D., Dean, College of Veterinary & Animal Sciences, G.B. Pant University of Agri. & Tech., Pantnagar, India

Prof. Alka Goel, Ph.D., Dean, College of Community Science, G.B. Pant University of Agri. & Tech., Pantnagar, India

Prof. R.S. Jadoun, Ph.D., Dean, College of Agribusiness Management, G.B. Pant University of Agri. & Tech., Pantnagar, India

Prof. Lokesh Varshney, Ph.D., Dean, College of Post Graduate Studies, G.B. Pant University of Agri. & Tech., Pantnagar, India

Prof. Avdhesh Kumar, Ph.D., Dean, College of Fisheries, G.B. Pant University of Agri. & Tech., Pantnagar, India

Prof. Subhash Chandra, Ph.D., Dean, College of Agriculture, G.B. Pant University of Agri. & Tech., Pantnagar, India

Prof. Ramesh Chandra Srivastava, Ph.D., Dean, College of Basic Sciences & Humanities, G.B.P.U.A.T., Pantnagar, India

EDITORIAL BOARD

Members

A.K. Misra, Ph.D., Ex-Chairman, Agricultural Scientists Recruitment Board, Krishi Anusandhan Bhavan I, New Delhi, India & Ex-Vice Chancellor, G.B. Pant University of Agriculture & Technology, Pantnagar

Anand Shukla, Director, Reefberry Foodex Pvt. Ltd., Veraval, Gujarat, India

Anil Kumar, Ph.D., Director, Education, Rani Lakshmi Bai Central Agricultural University, Jhansi, India

Ashok K. Mishra, Ph.D., Kemper and Ethel Marley Foundation Chair, W.P. Carey Business School, Arizona State University, U.S.A.

Binod Kumar Kanaujia, Ph.D., Professor, School of Computational and Integrative Sciences, Jawahar Lal Nehru University, New Delhi, India

D. Ratna Kumari, Ph.D., Associate Dean, College of Community / Home Science, PJTSAU, Hyderabad, India

Deepak Pant, Ph.D., Separation and Conversion Technology, Flemish Institute for Technological Research (VITO), Belgium

Desirazu N. Rao, Ph.D., Honorary Professor, Department of Biochemistry, Indian Institute of Science, Bangalore, India

G.K. Garg, Ph.D., Ex-Dean, College of Basic Sciences & Humanities, G.B. Pant University of Agri. & Tech., Pantnagar, India

Humnath Bhandari, Ph.D., IRRI Representative for Bangladesh, Agricultural Economist, Agrifood Policy Platform, Philippines

Indu S. Sawant, Ph.D., Principal Scientist, ICAR National Research Centre for Grapes, Pune, India

Kuldeep Singh, Ph.D., Director, ICAR - National Bureau of Plant Genetic Resources, New Delhi, India

Muneshwar Singh, Ph.D., Ex-Project Coordinator AICRP- LTFE, ICAR, Indian Institute of Soil Science, Bhopal, India

Omkar, Ph.D., Professor (Retd.), Department of Zoology, University of Lucknow, India

P.C. Srivastav, Ph.D., Professor (Retd.), Department of Soil Science, G.B. Pant University of Agriculture and Technology, Pantnagar, India

Prashant Srivastava, Ph.D., Soil Contaminant Chemist, CSIRO, Australia

Puneet Srivastava, Ph.D., Director, Water Resources Center, Butler-Cunningham Eminent Scholar, Professor, Biosystems Engineering, Auburn University, United States

R.K. Singh, Ph.D., Ex-Director & Vice Chancellor, ICAR-Indian Veterinary Research Institute, Izatnagar, U.P., India

Ramesh Kanwar, Ph.D., Charles F. Curtiss Distinguished Professor of Water Resources Engineering, Iowa State University, U.S.A.

S.N. Maurya, Ph.D., Professor (Retired), Department of Gynaecology & Obstetrics, G.B. Pant University of Agri. & Tech., Pantnagar, India

Sham S. Goyal, Ph.D., Professor Emeritus, Faculty of Agriculture and Environmental Sciences, University of California, Davis, U.S.A.

Umesh Varshney, Ph.D., Honorary Professor, Department of Microbiology and Cell Biology, Indian Institute of Science, Bangalore, India

V.D. Sharma, Ph.D., Dean Life Sciences, SAI Group of Institutions, Dehradun, India

V.K. Singh, Ph.D., Director, ICAR-Central Research Institute for Dryland Agriculture, Hyderabad, India

Vijay P. Singh, Ph.D., Distinguished Professor, Caroline and William N. Lehrer Distinguished Chair in Water Engineering, Department of Biological and Agricultural Engineering, Texas A & M University, U.S.A.

Nikitin Georgy, Ph.D., Vice-Rector cum Professor St. Petersburg State University of Veterinary Medicine St. Petersburg, Russia

Sanjay Jambhulkar, Ph.D., Ex-Scientific Officer 'H' Head Mutation Breeding Section Bhabha Atomic Research Centre, Mumbai Professor, Homi Bhabha National Institute, Mumbai

Vijay Kubsad, Ph.D., Adjunct Professor Washington State University USA

Kiran Tota-Maharaj, Ph.D., Professor Royal Agricultural University (RAU) Cirencester, Gloucestershire GL76JS England, UK

Ravindra P. Veeranna, Ph.D., Dean, Xavier University, College of Veterinary Sciences, Aruba

Javed Akhtar, Ph.D., University of Technology and Applied Sciences, Muscat

Basant Maheshwari, Ph.D., Western Sydney University, Australia

Vijay P. Singh, Ph.D. Professor Emeritus, Texas A&M University College station, Texas, USA

Sanjay Sharma, Ph.D. Director, Uttarakhand Council of Biotechnology

Krishna Nemali, Ph.D. Controlled Environment Agriculture Extension Specialist

Editor-in-Chief

K.P. Raverkar, Professor, G.B. Pant University of Agriculture and Technology, Pantnagar, India

Managing Editor

S.K. Guru, Ph.D., Professor, G.B. Pant University of Agriculture and Technology, Pantnagar, India

Assistant Managing Editor

Jyotsna Yadav, Ph.D., Research Editor, Directorate of Research, G.B. Pant University of Agriculture and Technology, Pantnagar, India

Technical Manager

S.D. Samantaray, Ph.D., Professor & Head, Department of Computer Engineering, G.B. Pant University of Agriculture and Technology, Pantnagar, India

Development

Dr. S.D. Samantaray, Professor & Head

Brijesh Dumka, Developer & Programmer

CONTENTS

Indian mustard: Phytoremediation tool for soil health management (Review)	1
M.L. DOTANIYA, C.K. DOTANIYA, KULDEEP KUMAR, JAKIR HUSSAIN, R.K. DOUTANIYA, H.M. MEENA and MANJU LATA	
From profile to problems: A study on socio-economic status and constraints of rural women in dairy farming	14
ADITI PATHAK and ARPITA SHARMA KANDPAL	
Diversification and intensification in rice–wheat cropping system for enhancing productivity under <i>Tarai</i> zone of Uttarakhand	20
PESALA SANTHA KUMAR, DINESH KUMAR SINGH, SUBHASH CHANDRA, ROHITASH SINGH and AJEET PRATAP SINGH	
Sensor based nitrogen application impact on productivity, economics and nutrient uptake in maize	25
AMIT BHATNAGAR and AJAY KUMAR	
Association of germination and seedling vigour attributes with green forage yield in oat (<i>Avena sativa</i> L.) genotypes through correlation and path coefficient analysis	31
DEVYANI RAMOLA, AKRITI BALLABH SANSKRITI JOSHI, MANISH MEHRA and BIRENDRA PRASAD	
Genetic divergence and yield trait impact in French bean (<i>Phaseolus vulgaris</i> L.)	43
BHAWANA MAMGAIN, B.P. NAUTIYAL, S.C. PANT, VAISHALI THAPA, HEIGRUJAM RIYASANA and MAYANK	
Arabic-gum based edible coatings preserving the post-harvest quality of Guava fruits	48
ESHA TEWARI and OMVEER SINGH	
Efficacy of catechol and plant growth regulators on the vegetative growth and flowering of African Marigold (<i>Tagetes erecta</i> L. cv. Pusa Narangi Gaiinda)	59
SURYANSH SRIVASTAVA, AFSAR AHMAD, MD. RAMJAN and KHAN BILAL MUKHTAR AHMED	
Host response of diverse pulse genotypes to root-knot nematode (<i>Meloidogyne incognita</i>)	67
SAROJ YADAV, EKTA RATHORE and ANIL KUMAR	
Effect of egg size on egg quality traits, fertility, hatchability and day-old chick weight	75
ISLAM UDDIN SHEIKH, AZMAT ALAM KHAN, ARNAB JYOTI KALITA, SHEIKH ADIL HAMID, IRFAN AKRAM BABA, HENNA HAMADANI, BUSHRA ZAFFER and INSHA AFZAL	
Pathomorphological studies on verminous pneumonia in a Gaddi goat	81
SWASTI SHARMA, SONALI MISHRA and R.D. PATIL	
Pathological findings in congestive heart failure in dog: A case report	85
MUNISH BATRA and STUTI SINGH	

Histopathological and haematological evaluation of the ameliorative effect of piperine on quinalphos-induced subacute toxicity in Swiss Albino Mice PREETI SINGH, VINOD KUMAR, PREETI BAGRI and DEEPIKA LATHER	89
Phytochemical screening and antioxidant activities of locally available medicinal plants PREETI BAGRI, VIJEYTA TIWARI, ARCHANA LOHIYA and VINOD KUMAR	99
Natural Farming Inputs (NFIs) as sustainable alternatives for enhancing the growth and development of Chickpea (<i>Cicer arietinum</i> L.) SHAIFALI and A.K. SHARMA	108
Integrating Bayesian Calibration, Hierarchical Spatial Regression, and Structural–Temporal Models to Explain and Predict Wheat Yield in the Tarai–Bhabar Belt of Uttarakhand, India NEHA BHATT and VINOD KUMAR	114
Phytochemical characterization and immuno-antioxidant potential of <i>Moringa oleifera</i> leaf extract in chicken lymphocytes ANAMITRA RUJ, SONU AMBWANI and LATA PALIWAL	128
Biochemical changes associated with triclosan exposure in the freshwater fish <i>Cyprinus carpio</i> MADHU SHARMA, YASHPAL, RIJUL RANA, DEEKSHA, DEEPIKA THAKUR and TARANG KUMAR SHAH	140
Assessment of awareness among respondents towards Pradhan Mantri Jan Dhan Yojana: A study in Haryana MEGHA GOYAL, SUMAN GHALAWAT, MINAKSHI, ATUL DHINGRA and MINI	148
Youth perception and constraints in agri-entrepreneurship: A factor analytic study JYOTI, SUMAN GHALAWAT, MEGHA GOYAL, NEELAM KAUSHAL, SUNIL KUMAR and VIKRANT HOODA	156
Design of Object Detection Model Using Deep Learning for Autonomous Driving in Adverse Weather Conditions: A GAN-Based Restoration and Depth-Aware Fusion Framework MUMUKSHU BHATT, SUBODH PRASAD, RAJESH SINGH, ASHOK KUMAR and POOJA TAMTA	165
A novel mechanical purification approach for <i>Grewia optiva</i> Fibre-Reinforced epoxy composites: Effect of fibre geometry on structural performance DEEPA SINGH, NEERAJ BISHT, TARUN KUMAR SAXENA and KAMAL RAWAT	172
Evaluating Long-Term rainfall and temperature trends across the Shipra River basin POONAM SINGH, MOHAN LAL, DHEERAJ KUMAR, P. K. SINGH and GOVIND VERMA	184
Rainfall-runoff modelling using soft computing techniques for various watersheds of Madhya Pradesh, India SEEMA KUSHWAHA and PRAVENDRA KUMAR	196
Prevalence and associated risk factors of functional constipation among the selected adult population of Pantnagar, U.S. Nagar, Uttarakhand, India JYOTI SINGH, NEETU DOBHAI, ARCHANA KUSHWAHA, N.C SHAHI and SABBU SANGEETA	204
Tracking nutritional transitions: A comparative study of child malnutrition (0–5 years) trends across districts of Madhya Pradesh SHALINI CHAKRABORTY	212
Determinants influencing tourist selection of rural tourism destinations using Garrett Ranking Technique: Evidence from Supi village, Uttarakhand NEHA PANDEY and KAMAL UPRETI	221

Pathological findings in congestive heart failure in dog: A case report

MUNISH BATRA* and STUTI SINGH

Department of Veterinary Pathology, College of Veterinary and Animal Sciences, G. B. Pant University of Agriculture and Technology, Pantnagar-263145 (U.S. Nagar, Uttarakhand)

**Corresponding author's email id: batramunish74@gmail.com*

ABSTRACT: This report describes a case of six-month-old male Labrador retriever presented for post-mortem examination at the Department of Veterinary Pathology, College of Veterinary and Animal Sciences, Pantnagar with a general appearance of overweight and oozing of blood-tinged fluid from nostrils. The owner reported that the dog was playing with his fellow dogs in the previous evening and died suddenly half an hour after the play after showing increased lethargy and occasional fainting episodes. Post-mortem examination revealed pale and irregular heart with dilated right ventricle. Tracheal mucosa was clear but there was sero-sanguinous frothy exudate in the tracheal lumen. All lobes of lungs were congested and dark red to purple colored. Sero-sanguinous frothy fluid was oozing from the cut surface of the lungs. Liver was enlarged and with dark reddish discoloration. Areas of necrosis were present on the surface of liver. Histopathological examination of liver revealed severe sinusoidal congestion throughout the parenchyma, a typical manifestation of the gross lesion, "Nutmeg liver". There was centrilobular necrosis of hepatocytes with replacement by fibrous connective tissue typically known as Cardiac Cirrhosis. Cardiac muscle fibres showed thinning and fragmentation. Lungs showed severe congestion of inter-alveolar wall capillaries, atelectasis, giant alveoli formation, interstitial fibrosis, and bronchiolar epithelial loss. This case highlights the progressive nature of congestive heart failure in dogs, emphasizing the need for early detection, comprehensive diagnostic evaluation, and long-term medical management.

Key words: Congestive heart failure, Dog

Dilated cardiomyopathy (DCM) and myxomatous mitral valve disease (MMVD) are the leading causes of congestive heart failure (CHF) in dogs, a progressive and life-threatening condition affecting cardiac function (Bagardi *et al.*, 2022). While MMVD is prevalent in small breeds and leads to mitral regurgitation with left-sided heart remodeling, DCM primarily affects large breeds, resulting in ventricular dilation and biventricular failure leading to development of chronic general congestion and subsequently, congestive heart failure (CHF) and finally death. In CHF, the heart is unable to pump adequate supply of blood for the metabolic needs of the body. Clinical signs of CHF are due to backward failure (congestion and edema) and forward failure (reduced CO). Clinically, CHF manifests with dyspnea, tachycardia, arrhythmias, syncope, pleural effusions, ascites, and exercise intolerance (Silva *et al.*, 2009-10). This communication describes a case of CHF in a Labrador dog.

Case

Six months old, white coloured, male, Labrador dog was presented to the Department of Veterinary

Pathology, College of Veterinary and Animal Sciences, Pantnagar on 8-3-2025 for post mortem examination with a general appearance of heavily overweight according to the reported age by the owner (Fig.1) and oozing of sero-sanguinous fluid from nostrils (Fig. 2). The owner reported that the dog was playing with its fellow dogs in the previous evening and died suddenly approximately 30 minutes after the play, following lethargy and occasional fainting episodes. Owner also reported that the dog had access to *ad libitum* food and feed supplements like multivitamin throughout the day with no structured diet schedule maintained.

Post-mortem examination revealed lesions on heart, lung and liver. Heart appeared pale, irregular with dilated right ventricle (Fig. 3). Tracheal mucosa was clear but there was presence of sero-sanguinous frothy exudate in the tracheal lumen (Fig. 4). All lung lobes on both sides were congested and dark red to purple in colour. There was oozing of the sero-sanguinous frothy fluid from the cut surface of the lungs. Liver was enlarged and both the surfaces of all the lobes were dark reddish in

discoloration. There were focal necrotic areas on the liver surface (Fig. 5).



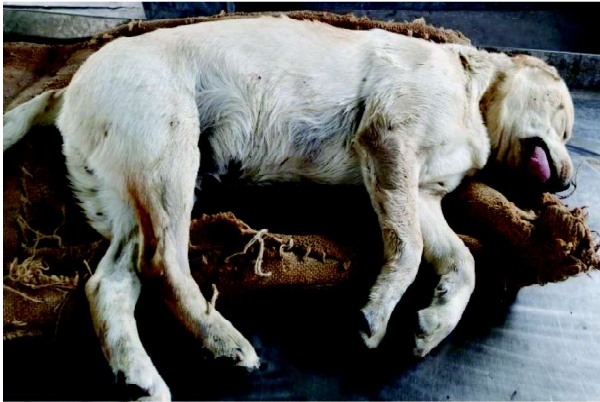

Fig. 1: Overweight dog

Fig. 2: Oozing of sero-sanguinous fluid from nostrils

Histopathological examination of the liver exhibited severe congestion of the large blood vessels throughout the parenchyma. There was severe congestion of the sinusoids in the hepatic lobules, throughout the parenchyma giving the liver a typical histopathological manifestation of “Nutmeg liver appearance”. There was necrosis of hepatocytes around the blood vessels i.e. centrilobular necrosis with replacement of dead hepatocytes by the fibrous connective tissue, typically known as Cardiac Cirrhosis (Fig. 6). Lungs showed severe congestion of large blood vessels as well of interalveolar wall capillaries throughout the parenchyma leading to thickening of the interalveolar wall (Fig. 7). There was collapse of alveolar walls throughout the parenchyma (Fig. 7) except at few places where there was formation of giant alveoli indicating alveolar emphysema (Fig. 8). There was severe fibrous connective tissue proliferation around many of the blood vessels throughout the parenchyma (Fig. 9). Loss of epithelium throughout the circumference of the bronchioles was seen in many bronchioles. Heart revealed thinning of cardiac muscle fibre bundles along with fragmentation of muscle fibre bundles at places. The nuclei in the cardiac muscle bundles were pyknotic and pushed towards the periphery in many of cardiac myocytes. It was flattened in many of the cardiac myocytes indicating coagulative necrosis in cardiac myocytes (Fig. 10).



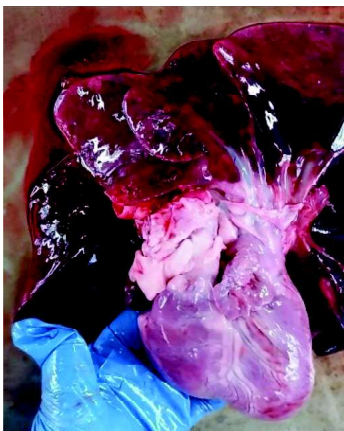

Fig. 3: Pale heart with dilated right ventricle



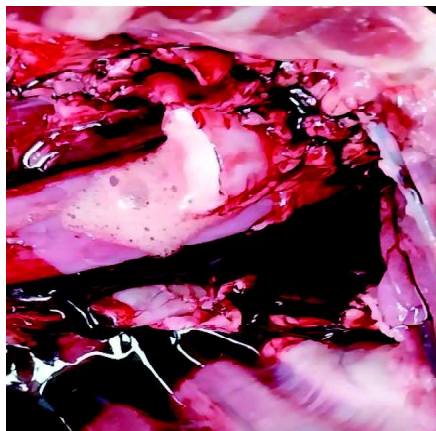

Fig. 4: Presence of sero-sanguinous frothy exudate in the tracheal lumen



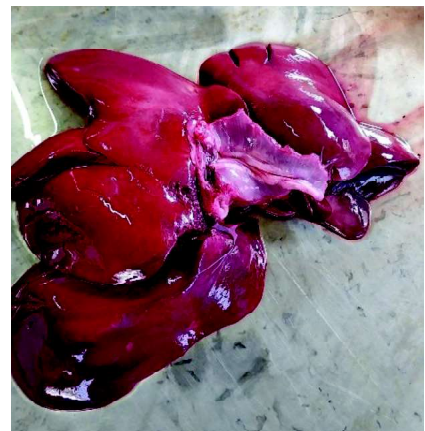

Fig. 5: Enlarged liver with dark reddish discoloration

DISCUSSION

In the present case, overweight and exercise intolerance was there which is in confirmation with the findings of Silva *et al.*, 2009-10. Dilated cardiomyopathy in dogs is the most common form of cardiomyopathy representing an end stage of myocardial failure (Fuentes and Swift, 1998) which eventually affects the liver, lungs and other body systems. The DCM is a progressive disorder characterized by reduction of systolic myocardial contractibility leading to a drop in cardiac output and subsequent development of CHF and death (Silva *et al.*, 2009-10). The development of DCM

in the present case might be due to disturbed body weight to heart weight ratio leading to more work load on heart, subsequently leading to development of DCM and CHF. Grossly, there was dilation of right ventricle of heart, severe dark discoloration of liver and dark purplish discoloration of lungs. These findings are in corroboration with that of Silva *et al.*, 2009-10 and Jadhav *et al.*, 2024 in Labrador dog and Sidhu *et al.*, 2022 in crossbred cattle. Histologically, liver showed congestion of large blood vessels along with congestion of sinusoids which is a typical manifestation of the gross lesion “Nutmeg liver”. Due to cellular hypoxia, the hepatocytes surrounding the central veins are the first

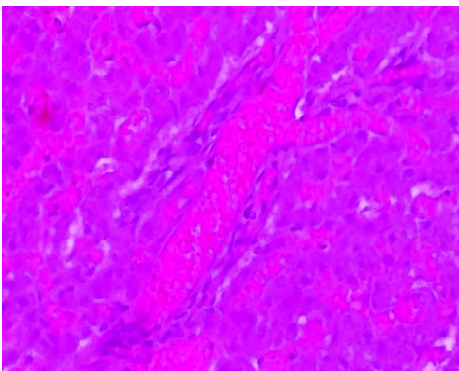

Fig. 6: Liver showing severe sinusoidal congestion, centrilobular necrosis and replacement by the fibrous connective tissue (H&E, ×400)

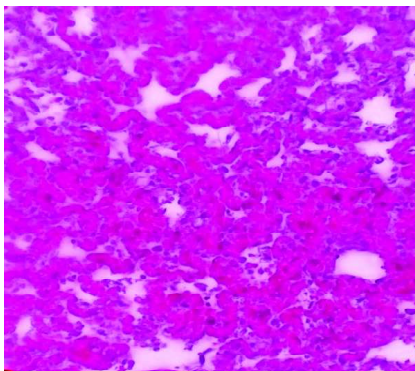

Fig. 7: Lungs showing severe congestion of interalveolar wall capillaries and collapse of alveolar walls. (H&E, ×100)

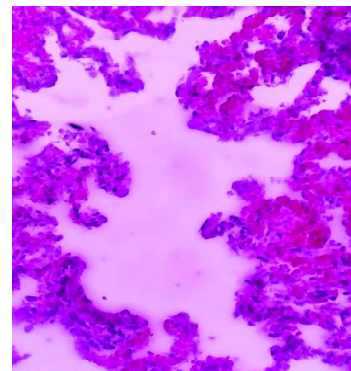

Fig.8: Lung depicting emphysema with formation of giant alveoli. (H&E, ×400)

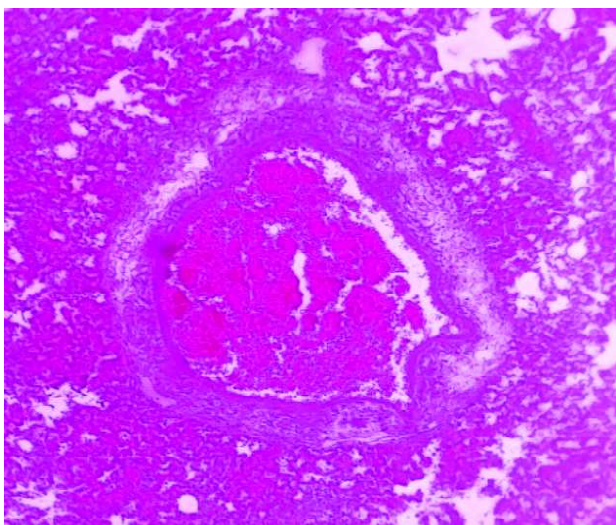

Fig. 9: Lung showing severe fibrous connective tissue proliferation around the blood vessel. (H&E, ×100)

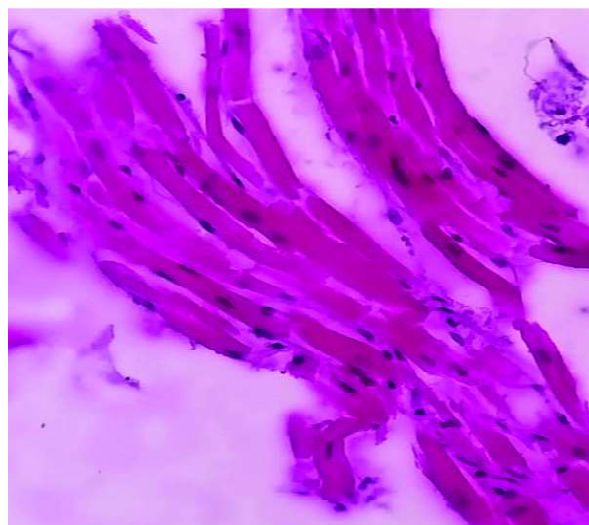

Fig. 10: Heart exhibiting thinning, fragmentation of cardiac muscle, pyknotic nuclei and peripheral location of nuclei. (H&E, ×400)

to die and thereby get replaced by the fibrous connective tissue, typically known as cardiac cirrhosis. These findings in liver are in corroboration with Jadhav *et al.*, 2024 in Labrador dog and Jones *et al.*, 2006. Lungs showed severe congestion of large blood vessels, interalveolar wall capillaries, thickening of the interalveolar wall, collapse of alveolar walls and severe fibrous connective tissue proliferation around blood vessels i.e. induration of lungs. Similar lesions have been reported by Jadhav *et al.*, 2024 and Jones *et al.*, 2006. Absence of heart failure cells in the present study might be due to delayed involvement of left side of the heart and consequently, the lungs, leading insufficient time for the development of heart failure cells, as also evident by the right DCM in the present case. Heart revealed thinning of cardiac muscle fibre bundles, fragmentation of muscle fibre bundles, and coagulative necrosis in cardiac myocytes. Similar lesions in heart have reported by Jadhav *et al.*, 2024 and Jones *et al.*, 2006.

The present case demonstrates severe congestive heart failure characterized by right ventricular dilation, pulmonary congestion and chronic hepatic congestion. The associated myocardial degeneration and necrosis indicate significant cardiac dysfunction leading to systemic venous congestion and sudden death. Early diagnosis and management of cardiac disorders in predisposed breeds are essential to prevent fatal outcomes.

REFERENCES

- Bagardi, M., Zamboni, V., Locatelli, C., Galizzi, A., Ghilardi, S., and Brambilla, P. G. (2022). Management of Chronic Congestive Heart Failure Caused by Myxomatous Mitral Valve Disease in Dogs: A Narrative Review from 1970 to 2020. *Animals*, 12(2): 209.
- Fuentes, V.L. and Swift, S. (1998). BSAVA Manual of small animal cardiorespiratory medicine and surgery. *British Small Animal Veterinary Association*, UK, Pp 172-174.
- Jadhav, M.N., Chandratre, G.A., Lather, D., Nehra, V. and Jangir, B.L. (2024). Acute myocardial infarction in a Labrador dog: A necropsy based study. *Haryana Veterinarian*, 63 (1): 109-111.
- Jones, T.C., Hunt, R.D. and King, N.W. (2006). *Veterinary Pathology*. 6th edition. Blackwell Publishing, USA.
- Sidhu, S., Randhawa, S.S., Saini, N. and Narang, A. (2022). A rare case of dilated cardiomyopathy in a crossbred cattle. *Haryana Veterinarian*, 61 (2): 304-306.
- Silva, I. D., Ratnayake, H. K. D. I. A., Wijesinghe, S. J., Weerasinghe, W. P. T. T., Wickramasinghe, W. A. D. C. H., Wickramasinghe, I. N. A., De Silva, D. D. N., Wanniarachchi, T. S., and Dangolla, A. (2009-2010). Diagnosis and treatment of congestive heart failure due to dilated cardiomyopathy in dogs: Three case studies. *Sri Lankan Veterinary Journal*, 56 & 57 (A): 25-31.

Received: February 25, 2026

Accepted: April 02, 2026